PATIENT INFORMATION

PATIENT NAME:	SEX:
BREATHE I Subject 002-001-M-J	F
CLINIC WHERE THE PROCEDURE WAS PERFORMED:	DATE PERFORMED:
Texas Sinus Center	September 11, 2007
CLINIC ADDRESS:	
34910 IH-10 West, #301	
CLINIC CITY/STATE/ZIP:	CLINIC PHONE NO.:
Boerne, TX 78006	830-816-3838
PHYSICIAN:	
Dr. James Atkins, Jr.	



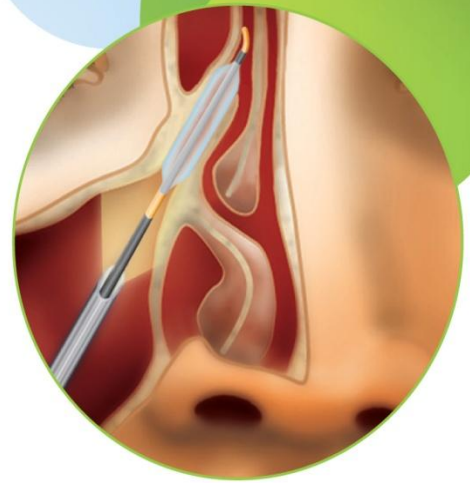

CASE STUDY

MEDICAL HISTORY:

- 77-year old female
- Seasonal allergies and chronic cough
- Maxillary disease only
- 2-year history of CRS
- Current episode prior to enrollment treated with 4-week course of antibiotics; topical and oral steroids also prescribed.

PROCEDURAL SUMMARY:

- Bilateral treatment in September 2007
- Local anesthesia with IV sedation

OUTCOMES:

Pre-Procedure (Baseline) CT Scan



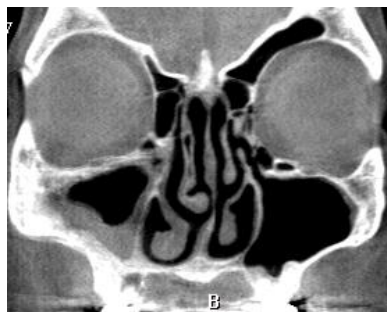

Follow-Up CT Scan at 3 months



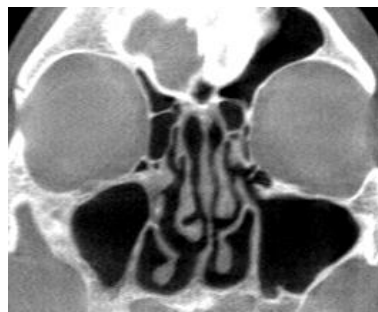

Overall Sino-Nasal Outcomes Test (SNOT 20)



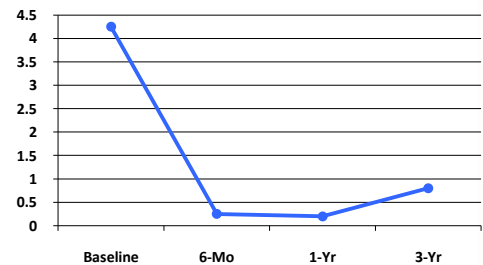

RESULTS:

- Radiographic confirmation of patent ostia at 3-Month Follow-Up
- Clinically meaningful symptomatic improvement (SNOT 20 decrease ≥ 0.8) sustained through long-term follow-up.
- 81% improvement in symptoms through 3 years (35 months) post-procedure.
 - **Baseline: 4.3** (4=severe problem; 5=problem as bad as it can be)
 - **3-Yr Follow-Up: 0.8** (0=no problem; 1=very mild problem)